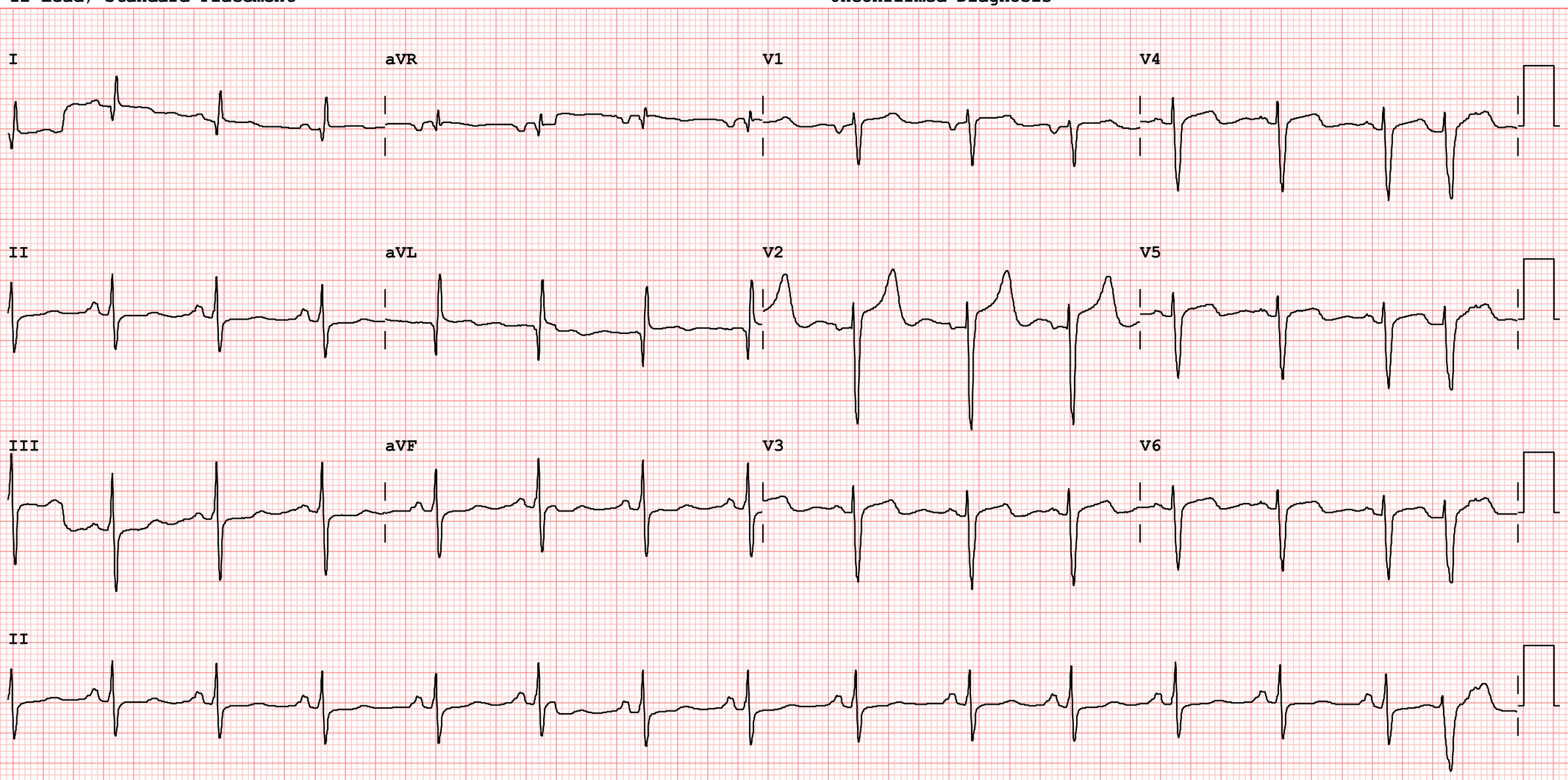
GOKARAPU SHYAMKUMAR 06/11/2021 15:57:10

53 Years Male SRINIVASA HEART CENTRE,HNK,WGL.

Rate	85	. SINUS RHYTHM	normal P axis, V-rate 50- 99
RR	706	. VENTRICULAR PREMATURE COMPLEX	V complex w/ short R-R interval
PR	150	. PROBABLE LEFT ATRIAL ENLARGEMENT	P >50mS, <-0.10mV V1
QRSD	85	. LEFT AXIS DEVIATION	QRS axis (-30,-90)
QT	339	. ABNORMAL R-WAVE PROGRESSION, LATE TRANSITION	QRS area<0 in V5/V6
QTcB	403	. BORDERLINE T WAVE ABNORMALITIES	T/QRS ratio < 1/20 or flat T
QTcF	381	. BORDERLINE ST ELEVATION, ANTEROLATERAL LEADS	ST >0.06mV, I aVL V2-V6
--AXIS--			
P	62		
QRS	-36		
T	60		

- ABNORMAL ECG -

12 Lead; Standard Placement Unconfirmed Diagnosis



Device: Speed: 25 mm/sec Limb: 10 mm/mV Chest: 10.0 mm/mV F 60~ 0.15-150 Hz 100B CL P?